LABORATORY ACTIVITY NO. 4

TISSUE

Scope of Laboratory Activity

This laboratory activity consists of four (4) worksheets:

Worksheet no. 1 Primary Tissues Worksheet no. 1.1 Epithelial Tissues

Worksheet no. 1.2 Connective Tissues

Worksheet no. 1.3 Muscle Tissues

Worksheet no. 1.4 Nervous Tissues

Worksheet no. 2 Microscopic Examination of the histologic section of tissues

Overview

As we continue our study of the human body, we progress from the cellular level of organization to the tissue level. In this laboratory activity, it will illustrate and explain four primary tissues in the human body. As well as differentiation of several subcategories on each type of tissues.

Objectives

After completing this worksheet, the student will be able to:

- 1. Identify the four primary tissues in the body and the subcategories.
- 2. Identify tissue subcategories through microscopic inspection of a prepared slide and through diagrams.
- 3. Describe the functions of the different tissue types
- 4. List specific areas in the body where the different tissue types can be found.

Materials Needed

- 1. Compound microscope
- 2. Histologic sections of tissues
- 3. Colored pencils

Worksheet no.1 Primary Tissues

1. Identify primary tissues.

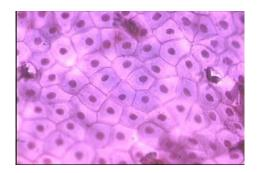

Figure 1._____

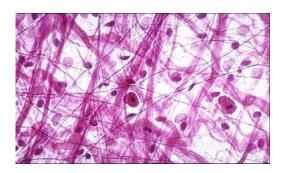

Figure 2. _____

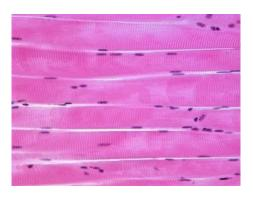

Figure 3._____

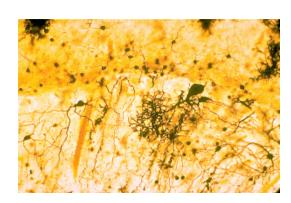

Figure 4. _____

Worksheet no.1.1 Epithelial Tissue

A. Matching type.

An epithelial tissue type could have more than one function.

- a. Absorption
- e. Movement of substances over the epithelial surface
- b. Diffusion
- f. Protects underlying tissues in areas subjected to abrasion
- c. Distensibility
- g. Secretion
- d. Filtration
- _____ 1. Stratified squamous epithelium lining the mouth.
- 2. Simple squamous epithelium forming air sacs of the lung.
- _____ 3. Simple cuboidal epithelium forming kidney tubules.
- 4. Ciliated pseudostratified epithelium lining the nasal cavities.
- _____ 5. Simple squamous epithelium forming mesothelium of serous membranes.

- _____ 6. Nonciliated simple columnar epithelium lining the stomach.
- 7. Transitional epithelium lining the ureters.
- B. Photomicrograph of the epithelial tissue.
 - 1. Label the parts of the epithelial tissue.
 - 2. Identify the types of epithelial tissue.

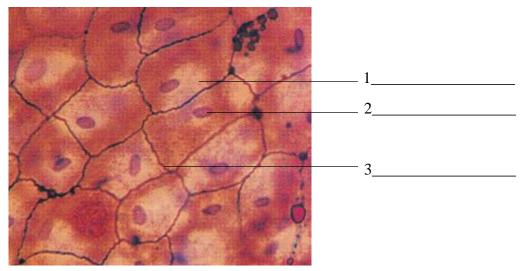

Figure 4._____

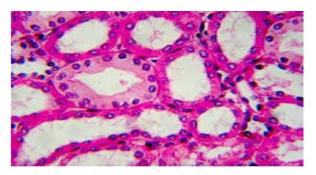

Figure 5._____

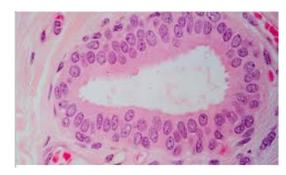

Figure 6._____

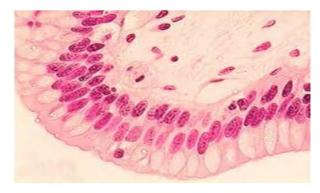

Figure7._____

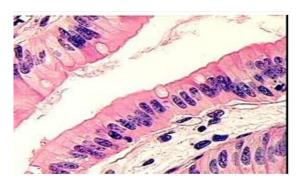

Figure 8._____

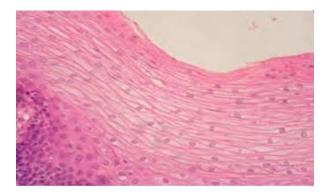

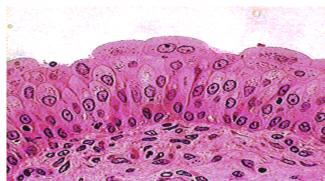

Figure 9._____

Figure	10.							

Worksheet no.1.2 Connective Tissue

- A. Identify the following connective tissue types. Insert the appropriate letter or corresponding terms in the answer blanks.
 - A. Adipose connective tissue
 - B. Areolar connective tissue
 - C. Dense fibrous connective tissue
 - D. Osseous tissue
 - E. Reticular connective tissue
 - F. Hyaline cartilage

1.	provides great strength through parallel bundles of
	collagenic fibers: found in tendons.
2.	acts as a storage depot of the skin.
3.	composes the dermis of the skin.
4.	forms the bony skeleton.
5.	composes the basement membrane and packages
	organs; includes a gel-like with all categories of fibers and many cells types.
5.	forms the embryonic skeleton and the surfaces of
	bones at the joints; reinforces the trachea,
7.	provides insulation for the body.
8.	structurally amorphous matrix, heavily invaded with
	fibers; appears glassy and smooth.

- 9. _____contains cells arranged concentrically around a nutrient canal; matrix is hard due to calcium salts.
- 10. _____ forms the stroma or internal "skeleton" of lymph nodes, the spleen and other lymphoid organs.
- B. Photomicrograph of the connective tissues.
 - 1. Label the parts of the connective tissue
 - 2. Identify the types of connective tissue

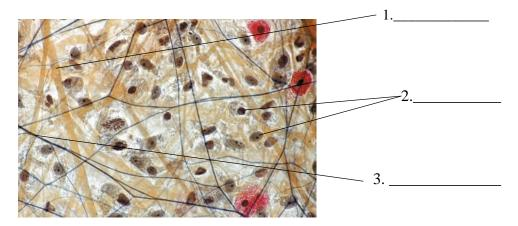

Figure 4. _____

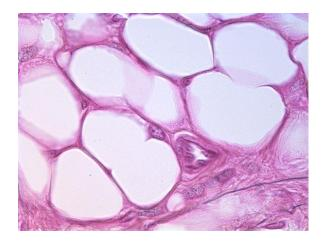



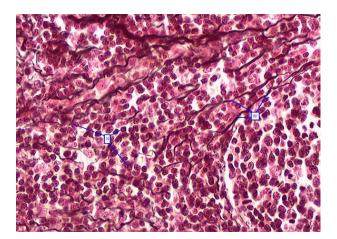

Figure 6. _____

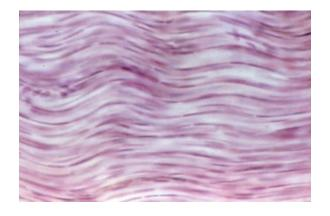

Figure 7. _____

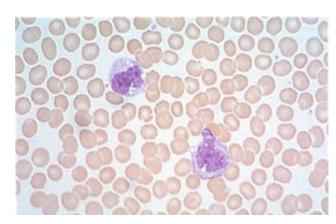

Figure 8. _____

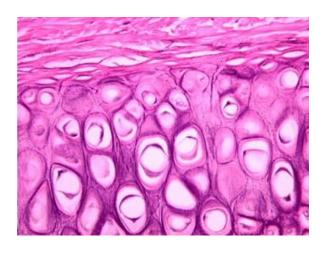

Figure 9. _____

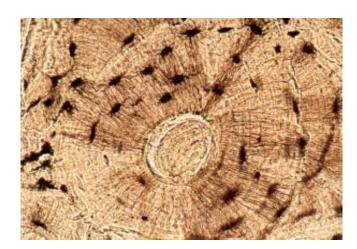

Figure 10. _____

Worksheet no. 1.3 Muscle Tissues

A. Three types of muscle tissue exhibit certain similarities and differences. Check (/) the appropriate spaces in the following table t indicate which muscle types exhibit each characteristics. (1 point each item)

Characteristics	Skeletal	Cardiac	Smooth
Voluntary controlled			
2. Involuntary controlled			
3. Banded appearance			
4. Single nucleus in each cell.			
5. Multinucleate			
6. Found attached to bones			
7. Allows you to direct your eyeballs.			
8. Found in the walls of			
stomach, uterus, and			
arteries.			
Contains spindle-shaped			
cells.			
10. Contains cylindrical cells			
with branching ends			
11. Contains long,			
nonbranching cylindrical			
cells			
12. Displays intercalated disks			
13. Concerned with locomotion			
of the body as a whole			
14. Changes the internal			
volume of an organ as it			
contracts.			
15. Tissue of the circulatory			
pump.			

- B. Photomicrograph of the muscle tissues.
 - 1. Label the parts of the muscle tissue.
 - 2. Identify the types of muscle tissue

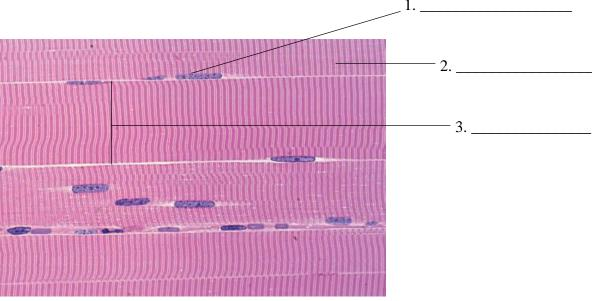

Figure 4. _____

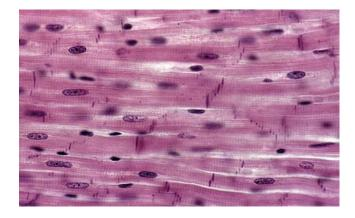

Figure 5. _____

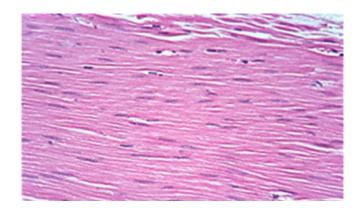

Figure 6. _____

Worksheet no. 1.4 Nervous Tissues

- A. Photomicrograph of nervous tissue
 - 1. Label the parts of the nervous tissue

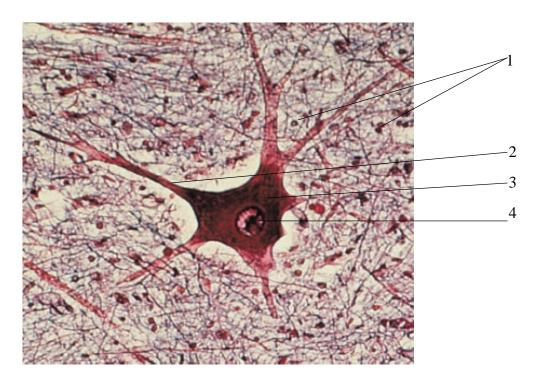

- 1. _____
- 2. ______
- 4.

Worksheet no. 2 Microscopic Examination of the histologic section of tissues

- 1. Examine the prepared microscope slides of the different tissues.
- 2. Draw and color the tissues.
- 3. Identify the tissue.
- 4. 2 points each

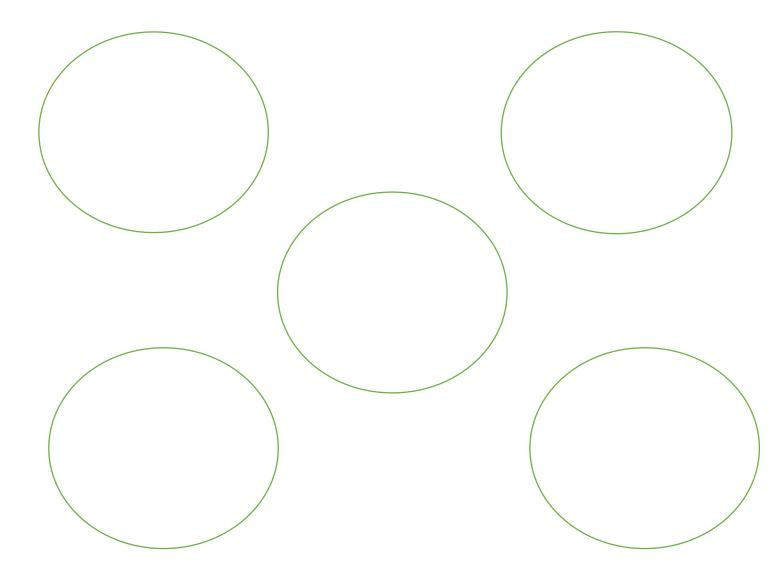

YOU MAY NOW PROCEED TO THE NEXT LABORATORY ACTIVITY

