# **Femoral Shaft Fracture**

Donnel Alexis Rubio, MD, FPOA Associate Professor, UP College of Medicine Clinical Associate Professor, Department of Orthopedics UP-PGH

## Introduction

Femoral shaft fracture has a bimodal distribution which peaks at 25 and 65 years of age with an incidence of 10 per 100000 population. It usually associated with other injuries such as ipsilateral femoral neck fracture, intertrochanteric fracture and distal femoral intraarticular fracture.

## Anatomy

The Femur is the largest and longest long bone in the body and is surrounded by large muscle mass in three individual compartments. It has an anterior bow and the normal neck-shaft angle is 120-135 degrees. The narrowest portion in the intramedullary canal of the femur is called isthmus. The surrounding large muscle mass in the femur causes a distinct deformity in the femur. In proximal femur fracture, the gluteus medius and minimus causes the proximal fragment in abduction, and the iliopsoas flexes and externally rotates it. The adductor muscle group pulls the distal fragment medially. In distal femur fracture, the same deforming forces is noted on the proximal fragment with the addition of the adductor group, while the distal fragment is flexed by the origin of the gastrocnemius.

Proximal femur fracture deforming forces.

Distal femoral fracture deforming forces

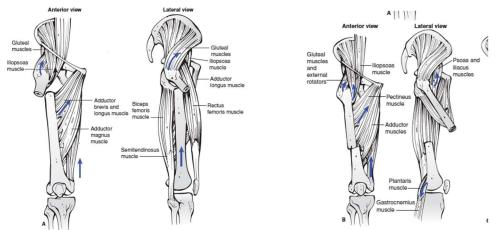

Court-Brown C et.al. Rockwood and Green's Fracture in adults. 8th edition

# **Mechanism of injury**

In adults, femoral shaft fracture is usually caused by high energy trauma such as motor vehicle accident, gunshot shot wound, and fall from a height. In contrast, in the elderly, is generally caused by low energy injury such as fall on level ground.

Classification: Descriptive:

# Open vs closed Anatomic Location: Proximal, Middle or distal third Configuration: Transverse, oblique, segmental, comminuted Peivis, Hip, and Thigh

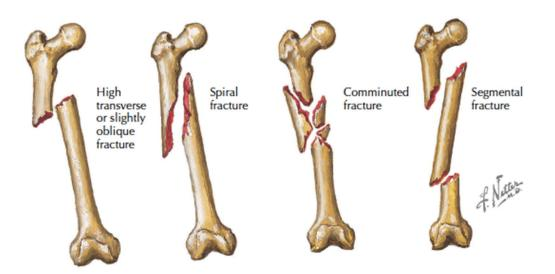

# Winquist and Hansen Classification:

2-1	Winquist and Hansen Classification of Fracture Comminution <sup>33,34</sup>	87878787
rade	Degree of Comminution	
)	No comminution	
I	Small butterfly fragment (<25%) or minimally com- minuted segment with at least 75% cortical con- tact remaining between the diaphyseal segments	
II	Butterfly fragment or comminuted segment with (approximately 25–50%) with at least 50% corti- cal contact between the diaphyseal segments	
Ш	Large butterfly fragment or comminuted segment (approximately 50–75%) with minimal cortical contact between the diaphyseal segments	
IV	Complete cortical comminution such that there is no predicted cortical contact between the diaph- yseal segments. Segmentally comminuted	

Court-Brown C et.al. Rockwood and Green's Fracture in adults.  $8^{\rm th}$  edition

AO Classification

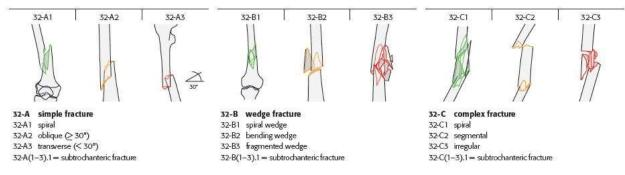

https://cms.aot-start.org/index.php/lower-extremity/femur-shaft/

#### Presentation

At the ER, the mechanism of injury, time of injury and place of injury should be reviewed.

On examination, ABCD of trauma should always be must be examined. Usual symptoms are pain, inability to ambulate/bear weight and gross deformity.

On physical examination, we should inspect for deformity/angulation/rotation. Softtissue injury must be evaluated. We should note that a skin injury may not positioned directly over the fracture site and may lie at a distant site. It may connect with the fractured bone under degloved skin. Hence any fracture associated with a wound in the same area must be deemed open until proven otherwise by surgical exploration.

Neurologic and specially vascular examination should be thorough, specially that with femoral shaft fracture can cause major blood (up to 1200cc) and the major blood supply of the leg originates from the femoral artery at the hunter's canal. Compartment syndrome is rare in the thigh.

### Treatment: Non-operative Treatment

### **Skeletal Traction**

Indications: Reserve for patients who cannot tolerated surgical management or for temporary immobilization.

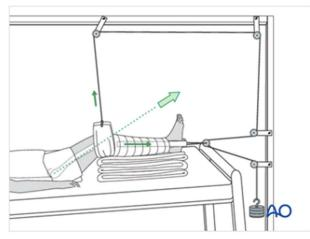

https://surgeryreference.aofoundation.org/orthopedic-trauma/adult-trauma/femoral-shaft/wedge-intact-middle-1-3-fractures/nonoperative-treatment-with-limited-resources#general-considerations

# **Operative Treatment: External Fixation**

Generally reserved for temporary fixation of open fractures and for damaged control orthopedics.

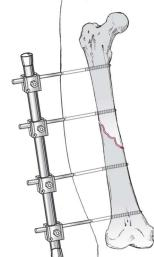

Court-Brown C et.al. Rockwood and Green's Fracture in adults. 8th edition

## **Intramedullary Nailing and Plate Fixation**

These methods offers more stable fixation compared to external fixation but there is a risk for infection. IM nailing has the advantage of preserving the soft tissue and the periosteal blood supply. Biomechanically, it also has an advantage in controlling the rotation, translation and alignment. For plates fixation, it is usually used on fracture with metaphyseal or epiphyseal extension.

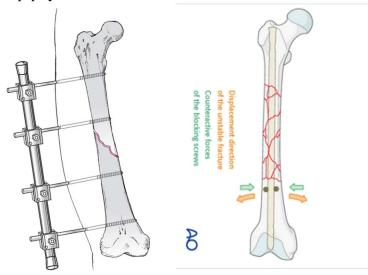

https://surgeryreference.aofoundation.org/orthopedic-trauma/adult-trauma/femoral-shaft/simple-transverse-middle-1-3fractures/antegrade-nailing#poller-screw-blocking-screw-

Court-Brown C et.al. Rockwood and Green's Fracture in adults. 8th edition

# **Complications:**

Malunion Non-union Infection (from open fracture) Neurovascular injury

References:

Court-Brown C et.al. Rockwood and Green's Fracture in adults. 8<sup>th</sup> edition Egol K, Koval K and Zuckerman J. Handbook of Fractures. Fourth edition. 2010. Lippincott, Williams and Wilkins.

Iannoti J et.al. The Netter Collection of Medical Illustration. Musculoskeletal System Part III.  $2^{\rm nd}\,edition$ 

<u>https://surgeryreference.aofoundation.org/orthopedic-trauma/adult-</u> <u>trauma/femoral-shaft/simple-transverse-middle-1-3-fractures/antegrade-</u> <u>nailing#poller-screw-blocking-screw-</u>

https://surgeryreference.aofoundation.org/orthopedic-trauma/adult-trauma/femoralshaft/wedge-intact-middle-1-3-fractures/nonoperative-treatment-with-limitedresources#general-considerations

https://cms.aot-start.org/index.php/lower-extremity/femur-shaft/